Consistent with Acne rosacea

Pearls



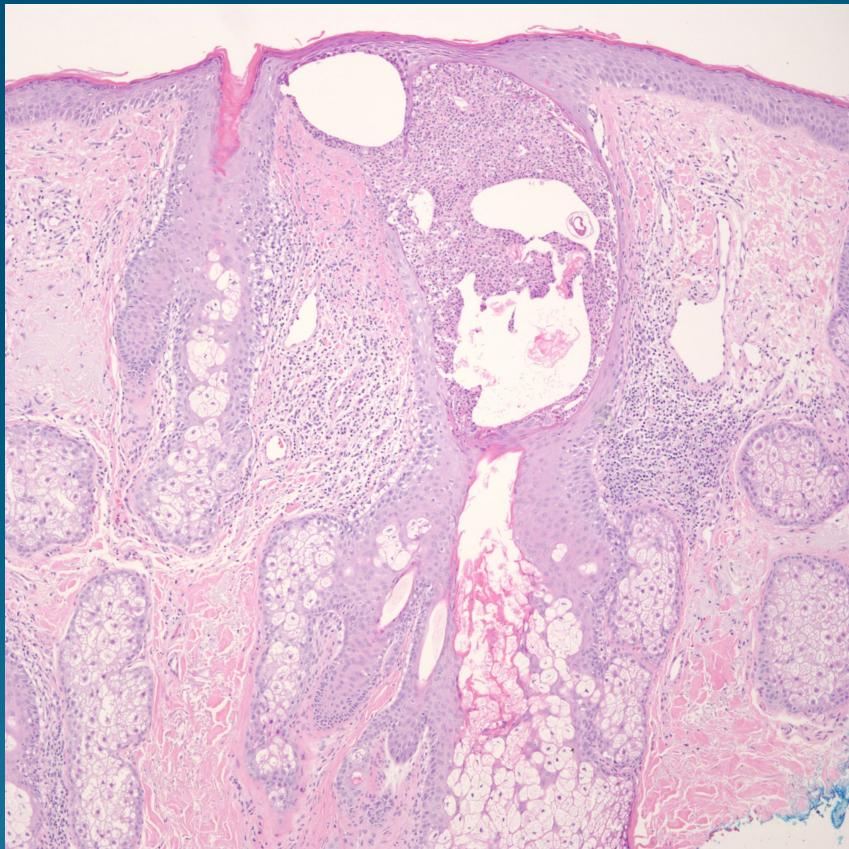

- Variable histopathology depending upon clinical stage of disease
- Folliculitis, telangiectasia, spongiosis, and late granulomatous/edematous phases
- Demodex possible causal association but not necessary for diagnosis